### CASE REPORT Open Access



# Case report: synovial sarcoma of the axilla with brachial plexus involvement

Ziyad M. Mohaidat<sup>1,2\*</sup>, Abed-Allah A. Saleh<sup>3</sup>, Salah Al-gharaibeh<sup>3</sup> and Ibrahim R. Yousef<sup>3</sup>

#### **Abstract**

**Background:** Synovial sarcoma is a rare soft tissue sarcoma which most commonly affects the extremities of young adults. Axilla involvement by this sarcoma is very rare especially with involvement of the brachial plexus. This combination adds to the challenge in approaching such tumors which might significantly affect survival and function.

Case presentation: Herein, we present a 48-year-old female patient who presented with an isolated painless lump in her right axilla. Initially, her workup, looking for possible breast cancer, included fine-needle aspiration (FNA) which did not provide the diagnosis. Core-needle biopsy, performed later, revealed monophasic synovial sarcoma. Her workup studies revealed no metastasis. Then, through extensile deltopectoral approach, the tumor was dissected out from within the brachial plexus. Ulnar nerve was sacrificed in order not to compromise the surgical margins which were confirmed tumor free by final pathology. The patient did not receive chemotherapy or radiation upon consultations with medical and radiation oncology teams. Her follow-up revealed no tumor recurrence with no restriction of her right shoulder motion.

**Conclusion:** Our case report represents a very rare occurrence of synovial sarcoma in the axilla with involvement of the brachial plexus. When clinical and radiological findings are suggestive of soft tissue sarcoma of the axilla, we recommend getting core-needle biopsy rather than fine-needle aspiration for earlier diagnosis. Early referral and multidisciplinary approach may contribute to better management.

Keywords: Axilla, Synovial sarcoma, Brachial plexus, Deltopectoral approach

#### **Background**

Synovial sarcoma is rare, representing about 5–8% of all soft tissue sarcomas [1, 2]. It usually affects the extremities of young patients around the age of 35 years [1, 3]. Although called synovial sarcoma, it is rarely intra-articular [4].

Synovial sarcoma diagnosis is based on immuno-histochemical examination since it most commonly presents as a lump with no clinical or radiological diagnostic features [2]. Translocation (X; 18) is characteristic in about 90% of cases [3, 4].

The treatment of synovial sarcoma is usually a combination of wide surgical excision followed by adjuvant radiotherapy [1, 3, 4]. The role of chemotherapy is

controversial as either a neoadjuvant or an adjuvant therapy [1, 3, 4].

The case presented here represents a very rare occurrence of synovial sarcoma of the axilla with involvement of the brachial plexus adding to the challenging anatomical considerations of both the axilla and brachial plexus. We are describing the different clinical and radiological features of the patient together with the management approach.

#### **Case presentation**

This is a 48-year-old female patient who was referred after a biopsy of her right axillary mass revealed synovial sarcoma.

The patient incidentally noticed a painless mobile lump in her right axilla about 6 months prior to her biopsy. The mass did not change in size over this period. It was associated with increasing numbness involving her right ring and little fingers that was bothering her during her daily

<sup>\*</sup> Correspondence: zmmohaidat@just.edu.jo; zmmohaidat@gmail.com

<sup>1</sup>Orthopedic Surgery Division, Special Surgery Department, Faculty of
Medicine, Jordan University of Science and Technology, Irbid 22110, Jordan

<sup>2</sup>Orthopedic Department, King Abdullah University Hospital, Irbid, Jordan
Full list of author information is available at the end of the article



activities especially during the last 2 months. She reported no other masses in her breasts or elsewhere.

Her referring surgeon evaluated her initially for the possibility of breast cancer by ultrasound and mammogram; both of which were negative. So, he performed FNA initially which was inadequate. Then, core-needle biopsy was performed which revealed monophasic synovial sarcoma.

Physical examination of the right axilla showed:  $5 \times 5$  cm ill-defined mobile mass with smooth surface located in the apex of the axilla with no overlying skin changes. No adjacent masses or regional lymph nodes including axillary and cervical lymph nodes were felt. Her peripheral neurovascular examination was unremarkable except for mild decrease in superficial touch sensation in her right little and ring fingers.

Staging studies were performed including MRI of the axilla and CT angiogram for local vascular assessment. CT of the chest, abdomen, and pelvis with bone scan showed no evidence of metastasis.

MRI showed well-defined oval-shaped heterogeneous soft tissue mass in close proximity to the axillary artery with no definite encasement. The mass measured  $3 \times 3.3$  cm in axial diameter and  $4 \times 4$  cm craniocaudally (Figs. 1 and 2). The mass was isointense on T1 and slightly hyper intense on T2 with vivid enhancement post-gadolinium administration.

CT angiogram showed mild mass compression at axillary/brachial arteries transition with patent peripheral vessels (Fig. 3).

Based on the radiological and the histopathological findings, the plan was to proceed with mass excision after exploration of the axillary artery and the surrounding brachial

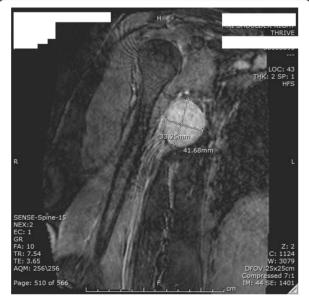

Fig. 1 MRI (coronal view of the heterogeneous axillary mass)

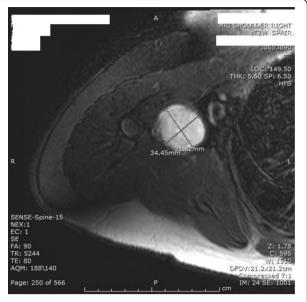

**Fig. 2** MRI (axial view) showing  $3 \times 3$  cm mass displacing the axillary artery

plexus. However, forequarter amputation and the need for adjuvant radiation were to be considered subsequent to the surgery.

The patient provided consent for the plan, and she was made aware that some neurological deficit is to be expected after surgery among other complications.

The tumor was exposed through extensile deltopectoral approach after developing intermuscular planes and reflecting pectoralis muscles. The tumor was located anteromedial to the third part of the axillary artery pushing the medial root of the median nerve anterolaterally and the origin of the ulnar nerve medially (Fig. 4). We were able to dissect out the axillary artery and the median nerve easily away from the tumor. However, the

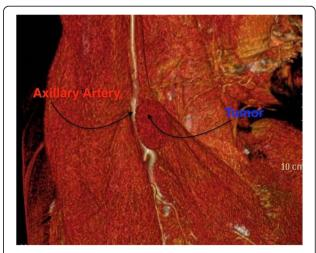

Fig. 3 CT angiogram showing the tumor compressing the axillary artery

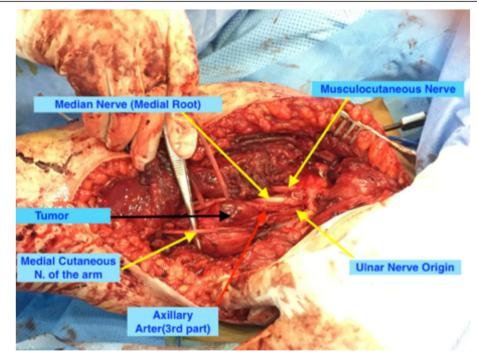

Fig. 4 Proximal extension of the tumor in between the axillary artery, the medial root of the median nerve and the origin of the ulnar nerve

ulnar nerve was intimately adherent to the tumor capsule, so we decided to sacrifice it to achieve tumor free margin (Fig. 5). Grossly, the tumor capsule was dissected out completely. No other masses were detected in the surgical bed.

The patient had unremarkable postoperative course. However, she lost her ulnar nerve function with loss of sensation involving her right little and ring fingers.

Her final histopathology revealed monophasic synovial sarcoma with microscopically free margins. The patient did not receive postoperative radiation. Upon follow-up, 9 months after surgery, no clinical or radiological recurrence was observed.

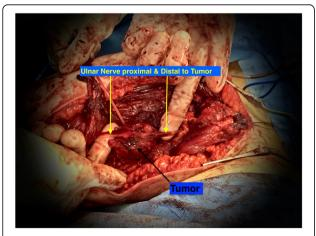

Fig. 5 The ulnar nerve was intimately adherent to the tumor

#### **Discussion**

Our patient represents a unique case of axillary synovial sarcoma arising from within the brachial plexus. This combination adds to the challenge in approaching such tumors which might significantly affect survival and function. This localization represents a very rare occurrence. In a study of a large referral population with malignant soft tissue tumors by Kransdorf [2], only 3% (32 out of 1093 patients) of axillary and shoulder malignant soft tissue tumors were synovial sarcoma.

Synovial sarcoma involving the brachial plexus is extremely rare. Upon review of multiple series of brachial plexus tumors [5–9] with a total of 524 patients, only two patients with the diagnosis of synovial sarcoma were detected [6, 9].

The patient's age is older than the usual age of occurrence between 15 and 40 years [4]. Older age can indicate a worse prognosis [3].

There might have been a delay in the diagnosis and treatment of this patient. This delay might be related to the rarity of synovial sarcoma especially in the axillary region; hence, it was not included in the differential diagnosis at least initially. The initial fine-needle aspiration (FNA) added to the delay as it was inconclusive for the diagnosis. Core-needle biopsy could have provided earlier diagnosis since it might be more helpful for the diagnosis of soft tissue sarcoma [10].

The possible role of neoadjuvant chemotherapy was discussed with the medical oncology team. Recognizing the

size and location of the lesion, together with the controversial role of chemotherapy in the treatment of adult synovial sarcoma [1, 3, 4] led to the decision that neoadjuvant chemotherapy, most likely, will not be of benefit in this situation.

Our patient did not receive postoperative radiation. The decision was made based on the size of the tumor being less than 5 cm and on the postoperative histopathological findings of tumor-free resection margins.

#### **Conclusions**

In conclusion, our case report represents a very rare occurrence of synovial sarcoma in the axilla with involvement of the brachial plexus. When clinical and radiological findings are suggestive of soft tissue sarcoma of the axilla, we recommend getting core-needle biopsy rather than fine-needle aspiration for earlier diagnosis. Early referral and multidisciplinary approach may contribute to better management.

#### **Abbreviations**

CT: Computed tomography; FNA: Fine-needle aspiration; MRI: Magnetic resonance imaging

#### Availability of data and materials

The datasets used and analyzed during this study are available from the corresponding author on reasonable request.

#### Authors' contributions

ZM made major contributions to the data analysis and manuscript writing. AS collected the data and participated in the manuscript writing and revision. SA participated in collecting data and writing of the manuscript. IY collected data and participated in the manuscript writing and revision. All authors read and approved the final manuscript.

#### Ethics approval and consent to participate

The patient signed an informed consent to use her medical records in our case report.

#### Consent for publication

Written informed consent for publication of the relevant medical information was obtained from the patient.

#### Competing interests

The authors declare that they have no competing interests.

#### **Publisher's Note**

Springer Nature remains neutral with regard to jurisdictional claims in published maps and institutional affiliations.

#### **Author details**

<sup>1</sup>Orthopedic Surgery Division, Special Surgery Department, Faculty of Medicine, Jordan University of Science and Technology, Irbid 22110, Jordan. <sup>2</sup>Orthopedic Department, King Abdullah University Hospital, Irbid, Jordan. <sup>3</sup>Jordan University of Science and Technology and King Abdullah University Hospital, Irbid, Jordan.

## Received: 28 February 2018 Accepted: 3 August 2018 Published online: 13 August 2018

#### References

 Ferrari A, Gronchi A, Casanova M, Meazza C, Gandola L, Collini P, et al. Synovial sarcoma: a retrospective analysis of 271 patients of all ages treated at a single institution. Cancer. 2004;101:627–34.

- Kransdorf MJ. Malignant soft-tissue tumors in a large referral population: distribution of diagnoses by age, sex, and location. Am J Roentgenol. 1995; 164:129–34.
- Palmerini E, Staals EL, Alberghini M, Zanella L, Ferrari C, Benassi MS, et al. Synovial sarcoma: retrospective analysis of 250 patients treated at a single institution. Cancer. 2009;115:2988–98.
- 4. Wu Y, Bi W, Han G, Jia J, Xu M. Influence of neoadjuvant chemotherapy on prognosis of patients with synovial sarcoma. World J Surg Oncol. 2017;15: 101. https://doi.org/10.1186/s12957-017-1165-9.
- Das S, Ganju A, Tiel RL, Kline DG. Tumors of the brachial plexus. Neurosurg Focus. 2007;22:1–6. https://doi.org/10.3171/foc.2007.22.6.27.
- Jia X, Yang J, Chen L, Yu C, Kondo T. Primary brachial plexus tumors: clinical experiences of 143 cases. Clin Neurol Neurosurg. 2016;148:91–5.
- Huang JH, Zaghloul K, Zager EL. Surgical management of brachial plexus region tumors. Surg Neurol. 2004;61:372–8.
- Binder DK, Smith JS, Barbaro NM. Primary brachial plexus tumors: imaging, surgical, and pathological findings in 25 patients. Neurosurg Focus. 2004;16:E11.
- Siqueira MG, Martins RS, Teixeira MJ. Management of brachial plexus region tumours and tumour-like conditions: relevant diagnostic and surgical features in a consecutive series of eighteen patients. Acta Neurochir. 2009; 151:1080–98
- Kasraeian S, Allison DC, Ahlmann ER, Fedenko AN, Menendez LR. A comparison of fine-needle aspiration, core biopsy, and surgical biopsy in the diagnosis of extremity soft tissue masses. In: Clinical Orthopaedics and Related Research.; 2010. p. 2992–3002.

#### Ready to submit your research? Choose BMC and benefit from:

- fast, convenient online submission
- thorough peer review by experienced researchers in your field
- rapid publication on acceptance
- support for research data, including large and complex data types
- gold Open Access which fosters wider collaboration and increased citations
- maximum visibility for your research: over 100M website views per year

#### At BMC, research is always in progress.

Learn more biomedcentral.com/submissions

