

CASE REPORT Open Access

Synchronous gastric adenocarcinoma and gastrointestinal stromal tumor (GIST) of the stomach: A case report

Theodosios Theodosopoulos¹, Dionysios Dellaportas^{1*}, Vasiliki Psychogiou¹, Konstantinos Gennatas³, Agathi Kondi-Pafiti², Georgios Gkiokas¹, Ioannis Papaconstantinou¹ and Georgios Polymeneas¹

Abstract

Gastrointestinal stromal tumors (GISTs) are rare mesenchymal neoplasms of the gastrointestinal tract (1%), and stomach is the most common location involved. However, the co-existence of gastric adenocarcinoma and GIST is very rare. A case of an 80-year-old male with a simultaneous presentation of a gastric adenocarcinoma and GIST is presented. Various hypotheses have been proposed in order to explain this rare simultaneous development, but even though it's cause has not been proven yet.

Keywords: gastric adenocarcinoma gastrointestinal stromal tumor (GIST)

Background

Gastrointestinal stromal tumors (GISTs) the commonest non-epithelial tumors, are rare mesenchymal neoplasms of the gastrointestinal tract, accounting only for 1% of all gastrointestinal malignancies [1-3]. Interstitial cells of Cajal, which are responsible for gut motility, is believed to be GIST's precursors, because both express the receptor tyrosine kinase KIT (c-KIT) [4,5]. We present a rare case of synchronous occurrence of adenocarcinoma of the stomach in an 80-year-old male and GIST.

Case presentation

An 80-year-old male was admitted to our hospital complaining about epigastric discomfort after meals, nausea and weight loss of about 8 kg during the last three months. Mild anaemia was present, but physical examination and other laboratory tests were unremarkable. Esophagogastroscopy revealed an ulcerative mass in the gastric antrum on the lesser curvature measuring 4×6 cm. Pathology report of the endoscopic biopsies revealed a well differentiated intestinal type gastric adenocarcinoma. Chest and abdominal CT-scan for staging demonstrated no sites of distant metastasis. The patient underwent subtotal gastrectomy and Billroth-II

GISTs are the most common non-epithelial tumors of the digestive tract accounting for the 1% of all gastrointestinal malignancies and stomach is the most common location involved (40-60%). They were previously reported as leiomyomas, leiomyosarcomas, schwannomas, but the last decade and after the implementation of immunohistochemicals stains and electron microscopy, these tumors have been recognized as distinct pathological entity [1-6]. These tumors are believed to originate from interstitial cells of Cajal or their

¹2nd Department of Surgery, University Hospital Aretaieion, Athens, Greece Full list of author information is available at the end of the article



gastrojejunal anastomosis. During laparotomy a second nodule was palpated about 3 cm proximal to the neoplasm at the lesser curvature. Pathology examination confirmed the presence of a well differentiated intestinal type gastric adenocarcinoma measuring 6,5 cm in diameter, infiltrating the submucosa of the stomach (Figure 1), while none of the 21 resected lymph nodes contained metastasis. The second lesion, however, was a 3 cm GIST with intermediate malignant potential, having six mitoses per 50 high power fields, but with severe nuclear atypia and c-kit positive (Figure 2). The postoperative course was uneventful and the patient was discharged on the eighth postoperative day. The patient received imatinib as adjuvant therapy for the GIST, according to the international guidelines for GIST's risk stratification [1]. One year later on his follow up visit he remains clinically and radiographically disease free.

^{*} Correspondence: dellapdio@gmail.com

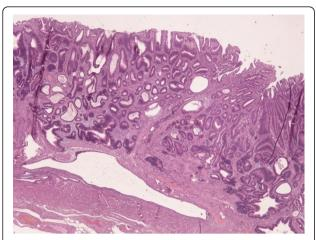

Figure 1 Microscopic image of adenocarcinoma

precursors, because both strongly express the c-KIT protein (CD117), which is a type III tyrosine kinase receptor encoded by the c-kit proto-ongogene [7]. These tumors often express BCL-2 (80%), CD34 (70%), SMA (35%), S-100 (10%) and desmin (5%) [8]. Based on that expression GISTs are the first kind of tumors for which targeted therapy was introduced, using imatinib, which is an inhibitor of receptor tyrosine kinases including KIT, platelet-derived growth factor receptors (PDGFRs), colony stimulating factor 1 receptor (c-FMS), breakpoint cluster region and abl gene fusion protein (BCR-ABL) and specifically blocks the adenosine-5'-triphosphate (ATP) binding site [9]. Rare cases of synchronous presentation of gastric adenocarcinoma and GIST have been previously reported [10-13], but no convincing explanation is still given for this coexistence. In our case gastric adenocarcinoma and GIST's site of occurrence were different, however, collision tumors have also been reported [14]. Simple coincidence could be the most

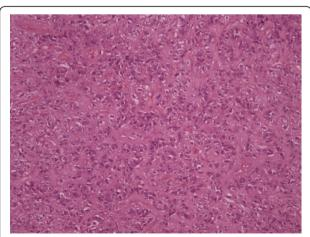

Figure 2 Microscopic image of GIST

obvious explanation, but gene mutations or influenced neighboring stomach tissues by the same carcinogen are another two hypothesis reported in the literature [10-15]. A combined genetic deregulation seems to be involved in the pathogenesis of these two entities. Surgical excision is the therapeutic approach for both of them following oncologic principles. The postoperative adjuvant therapy should include either chemotherapy for the adenocarcinoma, depending on the pathology report and disease stage and/or imatinib for the GIST depending on the risk category stratification according to the international guidelines.

Conclusions

Concurrent existence of gastric adenocarcinoma and GIST is a rare case and proven relation of this synchronous development has not been established. High clinical suspicion during laparotomy for another reason is required in order to detect GISTs, because they are asymptomatic and incidental findings most of the times. Surgical excision is the mainstay of therapy and further research is needed for explaining this simultaneous tumor development, if there is such.

Consent

Written informed consent was obtained from the patient for publication of this case report and any accompanying images. A copy of the written consent is available for review by the Editor-in-Chief of this journal.

Author details

¹2nd Department of Surgery, University Hospital Aretaieion, Athens, Greece. ²1st Department of Pathology, University Hospital Aretaieion, Athens, Greece. ³Department of Oncology, University Hospital Aretaieion, Athens, Greece.

Authors' contributions

TD designed the structure of the article, DD and VP performed research and wrote the paper, KG and AKP revised the article, GG and IP helped in coordination and to draft the manuscript, and GP gave the final approval of the version to be published. All authors read and approved the final manuscript.

Competing interests

The authors declare that they have no competing interests.

Received: 15 December 2010 Accepted: 26 May 2011 Published: 26 May 2011

References

- Miettinen , et al: Gastrointestinal stromal tumors: pathology and prognosis at different sites. Semin Diagn Pathol 2006, 23(2):70-83.
- Nowain A, Bhakta H, Pais S, Kanel G, Verma S: Gastrointestinal stromal tumors: clinical profile, pathogenesis, treatment strategies and prognosis. J Gastroenterol Hepatol 2005, 20:818-824.
- Dortok A, Gustavsson B, Sablinska K, Kindblom LG: Gastrointestinal stromal tumors: the incidence, prevalence, clinical course, and prognostication in the preimatinib mesylate era–a population-based study in western Sweden. Cancer 2005, 103:821-829.
- Kindblom LG, Remotti HE, Aldenborg F, Meis-Kindblom JM: Gastrointestinal pacemaker cell tumor (GIPACT): gastrointestinal stromal tumors show

- phenotypic characteristics of the interstitial cells of Cajal. *Am J Pathol* 1998, **152**:1259-1269.
- Feng F, Liu XH, Xie Q, Liu WQ, Bai CG, Ma DL: Expression and mutation of c-kit gene in gastrointestinal stromal tumors. World J Gastroenterol 2003, 9:2548-2551.
- Mazur MT, Clark HB: Gastric stromal tumors. Reappraisal of histogenesis. Am J Surg Pathol 1983, 7:507-519.
- Feng F, Liu XH, Xie Q, Liu WQ, Bai CG, Ma DL: Expression and mutation of c-kit gene in gastrointestinal stromal tumors. World J Gastroenterol 2003, 9:2548-2551.
- Fletcher CD, Berman JJ, Corless C, Gorstein F, Lasota J, Longley BJ, Miettinen M, O'Leary TJ, Remotti H, Rubin BP, Shmookler B, Sobin LH, Weiss SW: Diagnosis of gastrointestinal stromal tumors: A consensus approach. Hum Pathol 2002, 33:459-465.
- Buchdunger E, Cioffi CL, Law N, Stover D, Ohno-Jones S, Druker BJ, Lydon NB: Abl protein-tyrosine kinase inhibitor STI571 inhibits in vitro signal transduction mediated by c-kit and platelet-derived growth factor receptors. J Pharmacol Exp Ther 2000, 295:139-145.
- Maiorana A, Fante R, Maria Cesinaro A, Adriana Fano R: Synchronous occurrence of epithelial and stromal tumors in the stomach: a report of 6 cases. Arch Pathol Lab Med 2000, 124:682-686.
- Lin YL, Tzeng JE, Wei CK, Lin CW: Small gastrointestinal stromal tumor concomitant with early gastric cancer: a case report. World J Gastroenterol 2006. 12:815-817
- Bircan S, Candir O, Aydin S, et al: Synchronous primary adenocarcinoma and gastrointestinal stromal tumor in the stomach: A report of two cases. Turk J Gastroenterol 2004, 15:187-191.
- Rauf F, Ahmad Z, Muzzafar S, Hussaini AS: Synchronous occurrence of gastrointestinal stromal tumor and gastric adenocarcinoma: a case report. J Pak Med Assoc 2006, 56:184-186.
- Liu SW, Chen GH, Hsieh PP: Collision tumor of the stomach: a case report of mixed gastrointestinal stromal tumor and adenocarcinoma. J Clin Gastroenterol 2002, 35:332-334.
- Andea AA, Lucas C, Cheng JD, Adsay NV: Synchronous occurrence of epithelial and stromal tumors in the stomach. Arch Pathol Lab Med 2001, 125:318-319.

doi:10.1186/1477-7819-9-60

Cite this article as: Theodosopoulos *et al.*: Synchronous gastric adenocarcinoma and gastrointestinal stromal tumor (GIST) of the stomach: A case report. *World Journal of Surgical Oncology* 2011 9:60.

Submit your next manuscript to BioMed Central and take full advantage of:

- Convenient online submission
- Thorough peer review
- No space constraints or color figure charges
- Immediate publication on acceptance
- Inclusion in PubMed, CAS, Scopus and Google Scholar
- Research which is freely available for redistribution

Submit your manuscript at www.biomedcentral.com/submit

