CASE REPORT

Open Access

Radiation-induced cutaneous vasculopathy of the breast: a rare case report



Hilde Van Parijs^{1*}, Yves Sinove², Marilyn Carprieaux³ and Mark De Ridder¹

Abstract

Background Radiation therapy is often indicated as part of the treatment for breast cancer and is therefore used frequently worldwide. Vasculopathy is a general term used to describe any condition that affects blood vessels. We present a case report of a patient who presented with vasculopathy as a rare late side effect of radiation therapy to the breast.

Case presentation This 66-year-old woman was initially treated with breast-conserving surgery for early-stage receptor-positive left breast carcinoma. She received postoperative radiation therapy and hormonal treatment with tamoxifen. She developed sudden spontaneous painless ecchymosis spread over the whole irradiated area 1.5 years after finishing her radiation therapy. Tumor relapse was excluded. There was no associated vasculitis. The cause was presumed to be multifactorial. She had a history of smoking and was known to have hyperlipidemia. She had undergone several surgical treatments at the left breast one year after her initial breast-conserving treatment and was taking tamoxifen. Anti-inflammatory medicine and treatments increasing local blood flow were prescribed. The ecchymosis resolved completely within one month.

Conclusions Vasculopathy can occur as a rare late side effect of radiation therapy. It can be reversible. Prevention begins with carefully treating precipitating factors.

Keywords Breast cancer, Radiation therapy, Vasculopathy, Purpura, Ecchymosis, Late toxicity

Background

Radiation therapy (RT) of the breast is a standard treatment after breast-conserving surgery and is often indicated after mastectomy or in patients with lymph node involvement [1-3]. The most common acute side effects occur on the skin. These lesions appear within days to weeks and heal easily and completely. Chronic effects can take months to years to manifest. Late skin toxicity, such as hyperpigmentation, telangiectasia, and atrophy, is often observed and is mostly harmless but permanent. We report a case of sudden vasculopathy as a rare, late side effect of RT to the breast. To our knowledge, no similar case has been reported before.

Case presentation

A 66-year-old woman presented to her plastic surgeon a few days after she awoke one morning and noticed that her left breast had turned completely blue and almost black (Figs. 1 and 2a). There was no associated pain. There was no history of an accident or impact on the breast.

Two years earlier, she underwent breast conserving surgery with sentinel lymph node biopsy (sn) for invasive ductal cancer located in the upper external quadrant of the left breast, stage pT1cN0 (sn). Estrogen and progesterone receptor status was positive. There was no distant



© The Author(s) 2024. Open Access This article is licensed under a Creative Commons Attribution 4.0 International License, which permits use, sharing, adaptation, distribution and reproduction in any medium or format, as long as you give appropriate credit to the original author(s) and the source, provide a link to the Creative Commons licence, and indicate if changes were made. The images or other third party material in this article are included in the article's Creative Commons licence, unless indicated otherwise in a credit line to the material. If material is not included in the article's Creative Commons licence and your intended use is not permitted by statutory regulation or exceeds the permitted use, you will need to obtain permission directly from the copyright holder. To view a copy of this licence, visit http://creativecommons.org/licenses/by/4.0/. The Creative Commons Public Domain Dedication waiver (http://creativecommons.org/publicdomain/zero/1.0/) applies to the data made available in this article, unless otherwise stated in a credit line to the data.

^{*}Correspondence:

Hilde Van Parijs

Hilde.VanParijs@uzbrussel.be

¹ Department of Radiotherapy, UZ Brussel, Vrije Universiteit Brussel, Laarbeeklaan 101, Brussels 1090, Belgium

² Department of Plastic Surgery, A.S.Z, Merestraat 80, Aalst 9300, Belgium

³ Department of Pathology, A.S.Z, Merestraat 80, Aalst 9300, Belgium

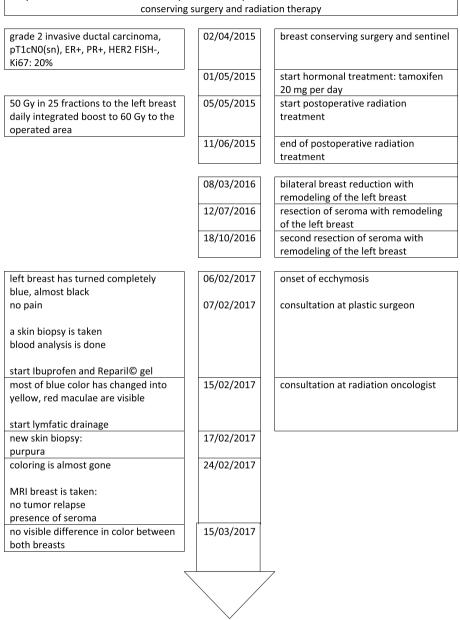

66-y-old Female with a sudden development of ecchymosis of the left breast 20 months after breast

Abbreviations: ER: estrogen receptor, PR: progesterone receptor, Gy: Gray, mg: milligram

Fig. 1 Patient timeline

metastasis. Surgery was performed uncomplicatedly, and her wounds healed well. Hormonal treatment with 20 milligrams (mg) of tamoxifen per day was started. She received postoperative RT to 50 Gy (Gy) in 25 fractions to the whole left breast with a simultaneous integrated boost of 0.4 Gy to the operated area to a total dose of 60 Gy, as was the standard dose prescription at that time. No unexpected acute side effects occurred. A localized moist desquamation of the skin at the boost area was present shortly after terminating RT and resolved quickly by applying hydrating crème. In the long term, she developed gross telangiectasia in the boost area.

According to her relevant previous history, she was diagnosed with sarcoidosis in 1978, during which she received corticosteroids for more than two years. In 1984, she needed corticosteroids again for skin a.

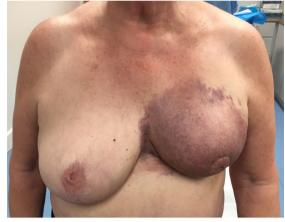

b.

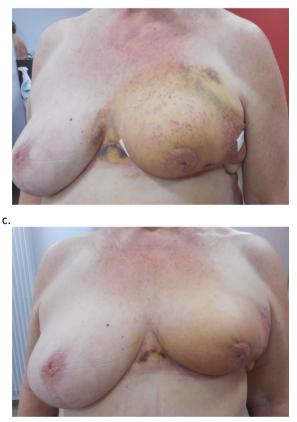

Fig. 2 Pictures. a Onset of ecchymosis, b After 1 week: the blue color had largely changed into yellow, purpura are present, known teleangiectasia are visible, bandages after biopsy, c After 2 weeks: most of the ecchymosis has resolved

sarcoidosis, and in 1989, she needed corticosteroids for liver sarcoidosis. She developed erythema nodosum in 1990. Corticosteroids were stopped in 1991. She had smoked cigarettes until 1990. She was treated for hypertension with 100 mg of atenolol per day and for hypertriglyceridemia with 10 mg of atorvastatin per day.

At the time of her breast cancer treatment, the patient had a large breasts, and the bra-size was the G-cup. One year after her breast cancer diagnosis, she underwent bilateral breast reduction. Four months later, she presented with a nodule in the left breast, which appeared to be a seroma. This was resected, and remodeling of the left breast was performed. Three months later, a new seroma had developed in the left breast that needed to be resected. Again, there was remodeling of the breast. At both times, the drain was left for several days.

The described episode occurred 4 months after this last intervention. The distinct bluish color was distributed throughout the whole breast and clearly delineated. The surgeon suspected a possible relationship with the delivered RT. Ibuprofen and a gel containing aescine and salicylate were prescribed. Blood analysis was also performed. Hematology, including leucocyte formula, revealed elevated reticulocytes (27/1000, reference 5-20/1000) and no other abnormalities. Coagulation factor levels, glycemia, iron status, renal function, inflammatory factor levels, pancreatic enzyme levels, and thyroid function were normal. Her liver enzymes revealed a slightly elevated yGT (42 U/L, reference 5-36 U/L), and the other liver enzymes were within the normal range. A high level of triglycerides (218 mg/dL, reference < 150 mg/dL) was present, with normal cholesterol. A full-thickness skin biopsy showed ectatic venules at the derm with intraluminal fibrin thrombi, as is observed in vasculopathy. There was a slight perivascular lymphocytic infiltrate. The epidermis and hypoderm were normal.

One week later, the blue color had largely changed to yellow (Fig. 2b). Red macula were visible. Gross telangiectasia was present around the boost area and in the inframammary fold. Their presence was known prior to this event. New full-thickness skin biopsies were performed, revealing a normal epidermis but dilated vessels and extravasation of red blood cells in the derm (Fig. 3). This led to the diagnosis of purpura. There were no signs of vasculitis. No tumor cells were observed. Manual lymphatic drainage of the breast was added to the treatment.

During the second week, a magnetic resonance imaging scan of the breasts was performed, excluding breast cancer relapse but revealing the remnant of a known seroma. At this time, the hematoma had almost completely vanished (Fig. 2c). The patient mentioned that lymphatic drainage offered relief.

One month after onset, the ecchymosis had completely resolved. The skin color no longer differed from that of the contralateral breast.

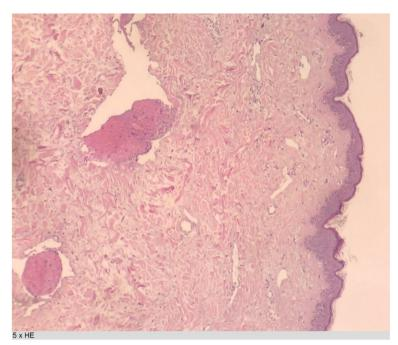

Fig. 3 Light microscopy of derm with ectatic venules and intraluminal thrombi

Discussion

Understanding radiation-induced vascular disease

Vasculopathy is a general term used to describe any condition that affects blood vessels. Purpura and ecchymoses are caused by extravasation of blood from the vasculature into the skin. The differential diagnosis can be divided into platelet disorders, vascular factor deficiencies and coagulation factor deficiencies. Disorders can be congenital. They can be associated with vasculitis or can be caused by trauma, medications, infections, or malignancy.

Radiation-induced vascular disease after RT to the heart, neck or brain is well known because of its serious, possibly fatal consequences. The clinical manifestations vary from coronary insults and myocardial infarction to heart failure and stroke. Pathology of these manifestations progresses slowly, and the duration from RT to clinical manifestations can exceed 10 years [4-6]. The cause of radiotherapy-induced coronary heart disease is suggested to be the induction or acceleration of atherosclerosis in conduit arteries located in the irradiated field [7]. The incidence is greater in patients with 'classical' risk factors, such as smoking, hypertension and obesity [8]. After RT of the neck, Silverberg et al. described in 1978 a pattern of atherosclerotic changes on angiography of the carotid arteries, even in areas unusual for the natural occurrence of arterial disease. Patients showing radiation-induced atherosclerosis were significantly younger and had significantly fewer generalized lesions than patients showing carotid vascular disease without associated RT [9]. In the brain, vasculopathic changes are thought to be a central diagnostic feature of late radiation injury. Wang et al. found 77 cases of delayed radiationinduced cerebrovasculopathy after pediatric intracranial irradiation [10]. There was a statistically significant correlation between increasing doses of radiation and earlier presentation.

The mechanism of radiation injury is similar in all blood vessels and has been linked mainly to endothelial dysfunction [11, 12]. Initial endothelial loss is followed by and partially overlapped by thrombi formation and hemorrhage. Long-term morphological changes include endothelial proliferation, basement membrane thickening, adventitial fibrosis, and vessel dilatation [13]. Among all blood vessels, capillaries are the most radiosensitive because they have only a single layer of endothelium. Well-differentiated endothelial cells, as found in dermal capillaries, undergo cellular senescence similar to aging and premature atherosclerosis. Senescence induced by DNA damage from irradiation could lead to slower growth and perhaps increased vascular permeability [14].

Microvascular dysfunction has been demonstrated [15]. This could be explained by the fact that irradiated tissues suffer from chronic oxidative stress accompanied by increased production of reactive oxygen species [16]. Overproduction of reactive oxygen species is also regarded as an integral part of atherosclerosis [17]. In vitro studies have suggested that radiation induces

endothelial activation characterized by activation of the transcription factor nuclear factor kappa beta (NF-KB), resulting in alterations in vascular adhesion molecule expression and chemokine and cytokine production [18–21]. The activated endothelium is prothrombotic as a result of leucocyte-endothelial cell or platelet-endothelial cell adherence, leucocyte infiltration into tissue and thrombus formation [22-24]. By comparing irradiated arteries with nonirradiated arteries from the same patient, it has been possible to confirm NF-KB activation by RT in humans [25]. Activation of NF-κB is regarded as one of the most important and early events in endothelial activation [26]. Leukocyte adhesion to endothelial cells and thrombi can block the vascular lumen, as can the growth of endothelial cell colonies during vascular regeneration [27–29]. These alterations cause chronic injury to endothelial cells, which can lead to visible changes over months to years. Fajardo described the morphologic patterns of the effect of radiation on mammalian tissues [30]. Radiation does not produce pathognomonic morphologic features. However, a consistent feature is the lack or paucity of a cellular inflammatory response. The most radiosensitive blood capillaries and sinusoids can exhibit irregular cytoplasm with the formation of pseudopodia, swelling of 'blebs' in the cytoplasm, detachment of endothelial cells from the basal lamina, cell pyknosis, rupture of the plasma membrane, thrombosis, and rupture of the capillary wall.

Causes and precipitating factors

The risk and severity of late reactions depend on several factors. Radiation-related treatment factors included the total dose, the dose per fraction, and the schedule of treatment. Late effects are generally more sensitive to changes in fraction size and less sensitive to changes in overall treatment time [31, 32]. When a relatively large dose of radiation is administered, blood vessels tend to develop edema, thrombosis, and hemorrhage. In contrast, when a lower dose of radiation is given, vascular injury is not initially evident but rather manifests as delayed telangiectasia formation and hemorrhagic infarcts until 1–2 years after the completion of radiation exposure [30, 33].

Patient-related factors include age at the time of RT, trauma, or surgery at an irradiated site and comorbidities, particularly those involving impaired vascularity, such as diabetes and hypertension [34, 35]. Patients with scleroderma and systemic lupus erythematosus are at increased risk of severe toxicity [36].

About this patient

Several factors could have triggered this incident. She had developed widespread telangiectasia, a sign of

Page 5 of 6

radiation-induced injury to the vessels of the irradiated breast. Blood analysis revealed an elevated level of serum lipids even though she was taking atorvastatin. Tamoxifen, which is known to be thrombotic, was used as part of her treatment. She had a history of smoking, although she had stopped smoking more than two decades ago. There was a history of skin sarcoidosis. She had undergone multiple surgical interventions in the treated breast.

The possible presence of a platelet disorder, a vascular factor, or a coagulation factor deficiency was ruled out as a precipitating comorbidity by history, clinical examination, and blood analysis. She did not have any congenital disorders that could be associated with vasculitis. No recent trauma or infection had occurred. Tumor relapse was not observed via magnetic resonance imaging of the breast.

However, which factor caused the sudden unset of this vasculopathic reaction is unclear. Most likely, this incident was multifactorial.

Treatment

Treatment of radiation-induced vasculopathy depends on the severity of the condition. For nonlife-threatening patients, treatment usually focuses on using medication to relax blood vessels and allow better blood flow. Medication can be prescribed to help prevent blood clots from forming. Radiation-induced atherosclerosis and stenosis of large vessels are treated as nonradiation-induced lesions without increased mortality [9].

Conclusions

The pathological processes of radiation injury are complex and begin immediately after radiation exposure, but the clinical and histological features may not become apparent for weeks, months, or even years after treatment. When patients present with radiation-induced vasculopathy, a thorough review of possible precipitating factors and exclusion of tumor relapse should be performed. Sufficient treatment of the known risk factors for atherosclerosis may be important for limiting late toxicity. Cutaneous vasculopathy can be reversible.

Abbreviations

RT	Radiation therapy
sn	sentinel node biopsy
ng	milligrams
Зy	Gray
J/L	units per liter
41	deciliter

NF-ĸB nuclear factor kappa B

Acknowledgements

Not applicable.

Authors' contributions

HVP and SY obtained the data and treated the patient. HVP wrote the main manuscript. All the authors wrote part of the text and read and approved the final manuscript. HVP prepared Fig. 1. HVP and YS prepared Fig. 2. MC prepared Fig. 3.

Funding

Not applicable.

Availability of data and materials

All data uses for this case report can be found in the electronic files of the patient at A.S.Z. Aalst and UZ Brussel, Belgium.

Declarations

Ethics approval and consent to participate Not applicable.

Consent for publication

Written informed consent was obtained from the patient for publication of this case report and any accompanying images. A copy of the written consent is available for review by the Editor-In-Chief of this journal.

Competing interests

The authors declare no competing interests.

Received: 9 October 2023 Accepted: 14 February 2024 Published online: 21 February 2024

References

- Smith BD, Bellon JR, Blitzblau R, Freedman G, Haffty B, et al. Radiation therapy for the whole breast: executive summary of an American Society for Radiation Oncology (ASTRO) evidence-based guideline. Pract Radiat Oncol. 2018;8:145–52.
- Recht A, Comen EA, Fine RE, Fleming GF, Hardenbergh PH, et al. Postmastectomy Radiotherapy: an American Society of Clinical Oncology, American Society for Radiation Oncology, and Society of Surgical Oncology Focused Guideline Update. J Clin Oncol. 2016;34:4431–42.
- Senkus E, Kyriakides S, Ohno S, Penault-Llorca F, Poortmans P, et al. Primary breast cancer: ESMO Clinical Practice guidelines for diagnosis, treatment and follow-up. Ann Oncol. 2015;26(Suppl 5):v8–v30.
- Darby SC, Ewertz M, McGale P, Bennet AM, Blom-Goldman U, et al. Risk of ischemic heart disease in women after radiotherapy for breast cancer. N Engl J Med. 2013;368:987–98.
- Dorresteijn LD, Kappelle AC, Scholz NM, Munneke M, Scholma JT, et al. Increased carotid wall thickening after radiotherapy on the neck. Eur J Cancer. 2005;41:1026–30.
- Ullrich NJ, Robertson R, Kinnamon DD, Scott RM, Kieran MW, et al. Moyamoya following cranial irradiation for primary brain tumors in children. Neurology. 2007;68:932–8.
- Stewart FA, Heeneman S, Te Poele J, Kruse J, Russell NS, et al. lonizing radiation accelerates the development of atherosclerotic lesions in ApoE-/- mice and predisposes to an inflammatory plaque phenotype prone to hemorrhage. Am J Pathol. 2006;168:649–58.
- Gaya AM, Ashford RF. Cardiac complications of radiation therapy. Clin Oncol (R Coll Radiol). 2005;17:153–9.
- Silverberg GD, Britt RH, Goffinet DR. Radiation-induced carotid artery disease. Cancer. 1978;41:130–7.
- Wang C, Roberts KB, Bindra RS, Chiang VL, Yu JB. Delayed cerebral vasculopathy following cranial radiation therapy for pediatric tumors. Pediatr Neurol. 2014;50:549–56.
- Fischer-Dzoga K, Dimitrievich GS, Griem ML. Differential radiosensitivity of aortic cells in vitro. Radiat Res. 1984;99:536–46.
- Paris F, Fuks Z, Kang A, Capodieci P, Juan G, et al. Endothelial apoptosis as the primary lesion initiating intestinal radiation damage in mice. Science. 2001;293:293–7.

- Reinhold HS, Calvo W, Hopewell JW, Van Den Breg AP. Development of blood vessel-related radiation damage in the fimbria of the central nervous system. Int J Radiat Biol Phys. 1990;18:37–42.
- Venkatesulu BP, Mahadevan LS, Aliru M, Yang X, Bodd MH, et al. Radiationinduced endothelial vascular injury: a review of possible mechanisms. JACC Basic Transl Sci. 2018;3:563–72.
- 15. Hatoum OA, Otterson MF, Kopelman D, Miura H, Sukhotnik I, et al. Radiation induces endothelial dysfunction in murine intestinal arterioles via enhanced production of reactive oxygen species. Arterioscler Thromb-Vasc Biol. 2006;26:287–94.
- Robbins MEC, Zhao W. Chronic oxidative stress and radiation-induced late normal tissue injury: a review. Int J Radiat Biol Phys. 2004;80:251–9.
- Victor VM, Rocha M, Solá E, Bañuls C, Garcia-Malpartida K, Hernández-Mijares A. Oxidative stress, endothelial dysfunction and atherosclerosis. Curr Pharm Des. 2009;15:2988–3002.
- Bonetti PO, Lerman LO, Lerman A. Endothelial dysfunction: a marker of atherosclerotic risk. Arterioscler Thromb Vasc Biol. 2003;23:168–75.
- Panés J, Anderson DC, Miyasaka M, Granger DN. Role of leukocyteendothelial cell adhesion in radiation-induced microvascular dysfunction in rats. Gastroenterology. 1995;108:1761–9.
- Gaugler MH, Squiban Č, van der Meeren A, Bertho JM, Vandamme M, Mouthon MA. Late and persistent upregulation of intercellular adhesion molecule-1 (ICAM-1) expression by ionizing radiation in human endothelial cells in vitro. Int J Radiat Biol Phys. 1997;72:201–9.
- Gaugler MH, Squiban C, Mouthon MA, Gourmelon P, van der Meeren A. Irradiation enhances the support of hemopoietic cell transmigration, proliferation and differentiation by endothelial cells. Br J Hematol. 2001;113:940–50.
- 22. Vereycken-Holler V, Aigueperse J, Gaugler MH. Radiation effects on circulating and endothelial cell interactions studied by quantitative real-time videomicroscopy. Int J Radiat Biol Phys. 2002;78:923–30.
- Quarmby S, Kumar P, Kumar S. Radiation-induced normal tissue injury: role of adhesion molecules in leukocyte-endothelial cell interactions. Int J Cancer. 1999;82:385–95.
- Salame MY, Verheye S, Mulkey SP, Chronos NA, King SB 3rd, et al. The effect of endovascular irradiation on platelet recruitment at sites of balloon angioplasty in pig coronary arteries. Circulation. 2000;101:1087–90.
- Halle M, Gabrielsen A, Paulsson-Berne G, Gahm C, Agardh HE, et al. Sustained inflammation due to nuclear factor-kappa B activation in irradiated human arteries. J Am Coll Cardiol. 2010;55:1227–36.
- 26. Collins T, Read MA, Neish AS, Whitley MZ, Thanos D, Maniatis T. Transcriptional regulation of endothelial cell adhesion molecules: NF-kappa B and cytokine-inducible enhancers. FASEB J. 1995;9:899–909.
- 27. Hopewell JW. Radiation biology in cancer research. New York: Raven Press: R. E. Meys and H. R. Withers; 1980. p. 449–59.
- Fajardo LV. Principles and practice of radiation oncology. 2nd ed. Philadelphia: J. B. Lippincott. Co; 1992. p. 114–23.
- Hopewell JW, Young CM. Changes in the microcirculation of normal tissues after irradiation. Int J Radiat Oncol Bio Phys. 1978;4:53–8.
- Fajardo LF. The pathology of ionizing radiation as defined by morphologic patterns. Acta Oncol. 2005;44:13–22.
- Thames HD Jr, Withers HR, Peters LJ, Fletcher GH. Changes in early and late radiation responses with altered dose fractionation: implications for dose-survival relationships. Int J Radiat Oncol Biol Phys. 1982;8:219–26.
- Fowler JF. The first James Kirk memorial lecture. What next in fractionated radiotherapy? Br J Cancer. 1984;6 Suppl:285–300.
- Murphy ES, Xie H, Merchant TE, Yu JS, Chao ST, Suh JH. Review of cranial radiotherapy-induced vasculopathy. J Neurooncol. 2015;122:421–9.
- 34. Chon BH, Loeffler JS. The effect of nonmalignant systemic disease on tolerance to radiation therapy. Oncologist. 2002;7:136–43.
- 35. Herold DM, Hanlon AL, Hanks GE. Diabetes mellitus: a predictor for late radiation morbidity. Int J Radiat Oncol Biol Phys. 1999;43:475–9.
- Lin A, Abu-Isa E, Griffith KA, ben-Josef E. Toxicity of radiotherapy in patients with collagen vascular disease. Cancer. 2008;113:648–53.

Publisher's Note

Springer Nature remains neutral with regard to jurisdictional claims in published maps and institutional affiliations.