RESEARCH

Open Access



Diagnostic accuracy of ultrasonographic features for lymph node metastasis in papillary thyroid microcarcinoma: a singlecenter retrospective study

Zeming Liu¹⁺, Wen Zeng²⁺, Chunping Liu^{1*}, Shuntao Wang¹, Yiquan Xiong¹, Yawen Guo¹, Xiaoyu Li¹, Shiran Sun¹, Tianwen Chen^{1,3}, Yusufu Maimaiti¹, Pan Yu¹ and Tao Huang^{1*}

Abstract

Background: Whether sonography is an appropriate imaging modality for cervical lymph nodes in patients with papillary thyroid microcarcinoma (PTMC) remains unclear. Hence, this study aimed to evaluate the diagnostic value of ultrasonography (US) features for lymph node metastasis in PTMC.

Methods: Seven hundred twelve patients with PTMC who underwent conventional ultrasonography examinations of the cervical lymph nodes were included. All included cases underwent total thyroidectomy plus prophylactic central lymph node dissection. The included lymph nodes were marked superficially, and the corresponding lymph nodes were completely removed and sent for pathological examination. The US features of lymph nodes with and without metastasis were compared, and the odds ratios of the suspicious US features were determined with univariate and multivariate analyses.

Results: Round shape, loss of an echogenic fatty hilum, cystic change, calcification, and abnormal vascularity were significantly more common in metastatic than nonmetastatic lymph nodes, whereas the boundary and echo did not significantly differ. Multivariate logistic regression analysis showed that round shape, loss of echogenic fatty hilum, cystic change, calcification, and abnormal vascularity were independent predictive factors for the assessment of metastatic lymph nodes. Round shape had the highest sensitivity of all variables, while loss of an echogenic fatty hilum had the highest specificity and accuracy. The area under the receiver operating characteristic curve, which was calculated to verify the relationship between the various US features and metastatic lymph nodes, was 0.793.

Conclusions: Our study found that the US features of round shape, cystic change, calcification, loss of echogenic fatty hilum, and abnormal vascularity were useful sonographic criteria for differentiating between cervical lymph nodes with and without metastasis.

Keywords: Ultrasonographic features, Lymph node metastasis, Papillary thyroid microcarcinoma

* Correspondence: 529716391@qq.com; huangtaowh@163.com; fac6myt@163.com

⁺Equal contributors

¹Department of Breast and Thyroid Surgery, Union Hospital, Tongji Medical College, Huazhong University of Science and Technology, Number 1277, Jiefang Road, Wuhan, Hubei Province, People's Republic of China Full list of author information is available at the end of the article



© The Author(s). 2017 **Open Access** This article is distributed under the terms of the Creative Commons Attribution 4.0 International License (http://creativecommons.org/licenses/by/4.0/), which permits unrestricted use, distribution, and reproduction in any medium, provided you give appropriate credit to the original author(s) and the source, provide a link to the Creative Commons license, and indicate if changes were made. The Creative Commons Public Domain Dedication waiver (http://creativecommons.org/publicdomain/zero/1.0/) applies to the data made available in this article, unless otherwise stated.

Background

According to the World Health Organization classification system, papillary thyroid microcarcinoma (PTMC) is defined as a thyroid cancer measuring \leq 1.0 cm in its greatest dimension [1]. Reportedly, PTMCs account for approximately 30% of all papillary thyroid cancers (PTCs) [2, 3].

Thyroid cancer, including PTMC, often metastasizes to the cervical lymph nodes, with lymph node metastasis occurring in 37.3% of all cases in one previous study [2]. Lymph node metastasis is the most important risk factor for recurrence and poor overall survival [4, 5]. Therefore, early detection of cervical lymph node metastasis plays an important role for planning the surgery and management of patients with PTMC [6].

Currently, sonography is the modality of choice for providing guidance for fine-needle aspiration biopsy and for imaging of cervical lymph nodes in patients with PTC, for both preoperative and postoperative surveillance [7]. However, whether sonography is also a good choice for cervical lymph node evaluation in patients with PTMC remains unclear. Accordingly, in the present study, we aimed to illustrate the diagnostic value of ultrasonographic (US) features for lymph node metastasis in PTMC.

Methods

Patients

Our study included 712 patients with PTMC who underwent conventional US examinations of the thyroid gland and cervical lymph nodes before surgery in Union Hospital, China, from January 2012 to July 2015. Our study was approved by the Ethics Committee of our hospital (name of the ethics committee: Ethics Committee of Union Hospital), and written informed consent was obtained from each patient before the US examination.

All patients evaluated in the study underwent total thyroidectomy plus prophylactic central lymph node dissection. Cases with inconsistent pre- and postoperative diagnoses were excluded, as were PTC patients with tumor size >1 cm. If a patient had multiple suspicious nodes, representative node was evaluated.

Ultrasonography evaluation

All conventional US examinations were performed by two independent ultrasound physicians with an Acuson S2000 diagnostic US system (Siemens Medical Solutions). The patients were examined in the supine position with a fully exposed neck. The included lymph nodes were marked superficially, and the corresponding lymph nodes were completely removed and sent for pathological examination. Calcifications of lymph nodes have been reported to appear as punctate microcalcifications and to present as psammoma bodies on cytology.

Statistical analysis

Initial clinical and pathological data were collected by using EpiData Software v3.1 (EpiData Association, Odense, Denmark). All statistical analyses were performed by SPSS software, version 13.0 (SPSS, Chicago, IL), and a two-tailed P value of less than 0.05 was considered as statistically significant. Comparisons of frequency distributions were performed with a χ^2 test. Multivariate logistic regression analysis was performed to determine independent sonographic predictors for lymph node metastasis from the US characteristics that showed statistical significance. Sensitivity, specificity, positive predictive value (PPV), negative predictive value (NPV), and accuracy for each US characteristic suspicious for malignancy were calculated. The diagnostic accuracy of predictions of malignancy was calculated with receiver operating characteristic (ROC) analysis.

Results

According to the histopathologic examination after thyroid surgery plus prophylactic central lymph node dissection, out of the 712 patients with PTMC, 256 and 456 presented with and without lymph node metastasis, respectively.

The sonographic characteristics of the lymph nodes are shown in Table 1. Compared to nonmetastatic lymph nodes, metastatic lymph nodes were more likely to present the following US characteristics: round shape (41.4 vs. 24.1%), loss of an echogenic fatty hilum (29.7 vs. 1.3%), cystic change (28.9 vs. 8.3%), calcification (34.4 vs. 5.7%) (each P < 0.001), and abnormal vascularity (32.8 vs. 22.7%) (P = 0.002). However, there were no significant differences between metastatic and nonmetastatic lymph nodes in terms of the US features of boundary (39.5 vs. 35.7%; P = 0.326) and echo (37.1 vs. 32.0%; P = 0.168).

The results of the multivariate logistic regression analysis of the features suggestive of metastatic lymph nodes are shown in Table 2. Five criteria (round shape, loss of echogenic fatty hilum, cystic change, calcification, and abnormal vascularity) were found to be independent factors indicative of metastatic lymph nodes (P < 0.05).

The sensitivity, specificity, PPV, NPV, and diagnostic accuracy of the useful sonographic features are shown in Table 3. The respective sensitivity, specificity, and accuracy for the prediction of metastatic lymph nodes were as follows: round shape 41.4, 75.9, and 63.5%; loss of echogenic fatty hilum 29.7, 98.7, and 73.9%; cystic change

Features	Negative LNM (<i>n</i> = 456)	Positive LNM (n = 256)	Р	
Boundary			0.326	
Well defined	293	155		
Poorly defined	163	101		
Echo			0.168	
Uniform	310	161		
Nonuniform	146	95		
Shape			< 0.001	
L/S ratio more than 2	346	150		
Round shape	110	106		
Echogenic fatty hilum			< 0.001	
Nonloss	450	180		
Loss	6	76		
Cystic change			<0.001	
Absent	418	182		
Present	38	74		
Calcification			< 0.001	
Absent	430	168		
Present	26	88		
Abnormal vascularity			0.002	
Absent	354	172		
Present	102	84		

Table 1 The basic characteristics and ultrasound features forthe lymph node in PTMCs

28.9, 91.7, and 69.1%; calcification 34.4, 94.3, and 72.8%; and abnormal vascularity 32.8, 77.6, and 61.5%. A receiver operating characteristic curve was calculated to verify the relationship between the number of US features and metastatic lymph nodes (Fig. 1). The area under the curve was 0.793, indicating that the accuracy of the test was good.

Discussion

Sonography has become the imaging method of choice to evaluate cervical lymph node metastasis in patients with PTMC, both for the initial staging and during the

Table 2 Multivariate analysis of the features suggestive ofmetastatic lymph nodes

	Ρ	HR	95% CI	CI	
			Lower bound	Upper bound	
Round shape	0.005	1.750	1.186	2.584	
Loss of echogenic fatty hilum	< 0.001	15.652	6.377	38.415	
Cystic change	< 0.001	3.662	2.255	5.946	
Calcification	< 0.001	4.287	2.476	7.421	
Abnormal vascularity	0.035	1.552	1.031	2.336	

subsequent surveillance following thyroidectomy [7, 8]. Moreover, it has been reported that a proportion of patients undergoing reoperation could potentially have been spared from a second surgical procedure shortly after the primary operation due to lateral neck recurrence if lateral neck metastasis had been detected preoperatively [9]. Therefore, early and accurate detection of lymph node metastasis of thyroid cancer and appropriate and prompt treatment thereof are very important in clinical practice.

Normal lymph nodes typically have an oval or elongated shape, with smooth outer contours. The ratio of the long axis (L) to the short axis (S) has been used as an indication of benign morphology. Normal lymph nodes that are reniform or oval have an L/S ratio of >2 [7]. On the other hand, malignant nodes tend to have a rounded morphology and therefore have an L/S ratio of ≤ 2 [10].

Ahuja et al. suggested that loss of fatty hilum is not a specific ultrasound feature for malignancy [11]. However, in the present study, loss of echogenic fatty hilum was found to be an independent factor to predict cervical lymph node involvement. Furthermore, compared to other US features, loss of fatty hilum had the highest sensitivity and NPV, but lower specificity. This result is consistent with previous reports [12, 13].

Calcifications in the metastatic lymph nodes may be formed by calcification of intravascular tumor thrombi or infarcted tips of malignant papillae [6, 14]. In the present study, the presence of microcalcifications was also found to be a typical sign that suggested cervical lymph node involvement. In accordance with our findings, Rosario et al. reported that calcification had a specificity and PPV of 100%, because this characteristic was not observed in any normal or reactive lymph nodes [8].

Normal cervical lymph nodes may show minimal central hilar vascularity with a branching arborization pattern extending from the echogenic hilum. In many instances, however, normal lymph nodes may appear avascular, without discernible intrinsic vascularity. Metastatic lymph nodes are characterized by any deviation from this normal pattern, with either peripheral flow or a chaotic internal vascular pattern [7]. However, the specificity of resistive indices has not been validated to distinguish benign from malignant nodes [15]. In our study, abnormal vascularity was an independent predicted factor for pathologic lymph nodes.

Some forms of suppurative lymphadenitis can demonstrate intranodal cystic changes; however, fortunately, in patients undergoing surveillance for known thyroid cancer, this condition is not commonly

US feature	Sensitivity (%)	Specificity (%)	PPV (%)	NPV (%)	Accuracy (%)
Round shape	41.4	75.9	49.1	69.8	63.5
Loss of echogenic fatty hilum	29.7	98.7	92.7	71.4	73.9
Cystic change	28.9	91.7	65.5	69.7	69.1
Calcification	34.4	94.3	77.2	71.9	72.8
Abnormal vascularity	32.8	77.6	45.2	67.3	61.5

Table 3 Predictive value of ultrasonography (US) features in thyroid lesions

encountered in clinical practice. Cystic changes are shown on ultrasound as small solitary cystic areas, multiple peripheral cystic areas, or almost complete replacement of the node by cystic formation [6]. Kessler et al. reported that cystic changes showed a specificity and PPV of 100% in the diagnosis of metastatic cervical lymph nodes in PTC [16]. Therefore, it can be concluded that cervical lymph nodes in PTC or PTMC are likely to present with cystic changes, and these must hence be considered as pathological changes [7, 17].

In our study, we showed that round shape, loss of echogenic fatty hilum, cystic change, calcification, and abnormal vascularity were independent factors associated with the risk of metastatic lymph nodes. Of note, most of these suspicious US features of loss of fatty hilum, calcification, cystic change, hyperechogenicity, and round shape had high specificity and PPV but low sensitivity and NPV.

Our study has certain limitations. First, this was a retrospective study and included only patients who underwent thyroid surgery or imaging follow-up during a short period. Therefore, selection bias is present. Second, we could not perform a node-by-node analysis of all lymph nodes and, instead, a level-by-level analysis was performed. In addition, only qualitative analyses

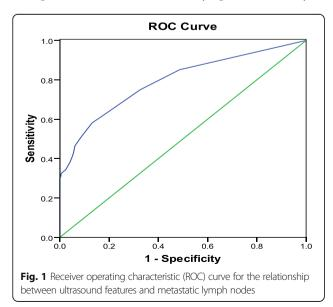

were performed, and, in future studies, quantitative analyses should also be used. Lastly, the study included a relatively small number of patients. Accordingly, further prospective large-scale studies will be necessary to resolve these issues.

Conclusions

The results of our study indicate that the US features of round shape, cystic change, calcification, loss of echogenic fatty hilum, and abnormal vascularity are useful sonographic criteria for differentiating cervical lymph nodes with and without metastasis.

Abbreviations

L: Long axis; NPV: Negative predictive value; PPV: Positive predictive value; PTC: Papillary thyroid cancer; PTMC: Papillary thyroid microcarcinoma; S: Short axis; US: Ultrasonography

Acknowledgements

None.

Funding

None.

Availability of data and materials

Please contact the author for data requests.

Authors' contributions

All authors contributed to the design of the study and writing of the manuscript. ZML, WZ, CPL, STW, YQX, YWG, XYL, SRS, TWC, YM, PY, and TH undertook the research and performed the analyses. All authors reviewed and approved the final version of the manuscript.

Competing interests

The authors declare that they have no competing interests.

Consent for publication

All the authors agree to publicate our articles: Diagnostic accuracy of ultrasonographic features for lymph node metastasis in papillary thyroid microcarcinoma: a single-center retrospective study in WJSO.

Ethics approval and consent to participate

Our study was approved by the Ethics Committee of Union Hospital and all study participants provided the informed consent.

Author details

¹Department of Breast and Thyroid Surgery, Union Hospital, Tongji Medical College, Huazhong University of Science and Technology, Number 1277, Jiefang Road, Wuhan, Hubei Province, People's Republic of China. ²Department of Ophthalmology, Zhongnan Hospital, Wuhan University, Wuhan, Hubei, China. ³Department of Breast and Thyroid Surgery, Affiliated Nanshan Hospital, Guangdong Medical University, Shenzhen, China.

Received: 30 August 2016 Accepted: 12 January 2017 Published online: 26 January 2017

- Sobin LH. Histological typing of thyroid tumours. Histopathology. 1990;16: 513.
- Zhao Q, Ming J, Liu C, Shi L, Xu X, Nie X, Huang T. Multifocality and total tumor diameter predict central neck lymph node metastases in papillary thyroid microcarcinoma. Ann Surg Oncol. 2013;20:746–52.
- Garrel R, Tripodi C, Cartier C, Makeieff M, Crampette L, Guerrier B. Cervical lymphadenopathies signaling thyroid microcarcinoma. Case study and review of the literature. Eur Ann Otorhinolaryngol Head Neck Dis. 2011;128: 115–9.
- Liu Z, Wang L, Yi P, Wang CY, Huang T. Risk factors for central lymph node metastasis of patients with papillary thyroid microcarcinoma: a metaanalysis. Int J Clin Exp Pathol. 2014;7:932–7.
- Mazzaferri EL, Kloos RT. Clinical review 128: current approaches to primary therapy for papillary and follicular thyroid cancer. J Clin Endocrinol Metab. 2001;86:1447–63.
- Sohn YM, Kwak JY, Kim EK, Moon HJ, Kim SJ, Kim MJ. Diagnostic approach for evaluation of lymph node metastasis from thyroid cancer using ultrasound and fine-needle aspiration biopsy. AJR Am J Roentgenol. 2010; 194:38–43.
- Shin LK, Olcott EW, Jeffrey RB, Desser TS. Sonographic evaluation of cervical lymph nodes in papillary thyroid cancer. Ultrasound Q. 2013;29:25–32.
- Rosario PW, de Faria S, Bicalho L, Alves MF, Borges MA, Purisch S, Padrao EL, Rezende LL, Barroso AL. Ultrasonographic differentiation between metastatic and benign lymph nodes in patients with papillary thyroid carcinoma. J Ultrasound Med. 2005;24:1385–9.
- Xiang D, Hong Y, Zhang B, Huang P, Li G, Wang P, Li Z. Contrast-enhanced ultrasound (CEUS) facilitated US in detecting lateral neck lymph node metastasis of thyroid cancer patients: diagnosis value and enhancement patterns of malignant lymph nodes. Eur Radiol. 2014;24:2513–9.
- Shapiro AL, Pincus RL. Fine-needle aspiration of diffuse cervical lymphadenopathy in patients with acquired immunodeficiency syndrome. Otolaryngol Head Neck Surg. 1991;105:419–21.
- 11. Ahuja A, Ying M. Sonography of neck lymph nodes. Part II: abnormal lymph nodes. Clin Radiol. 2003;58:359–66.
- Kim E, Park JS, Son KR, Kim JH, Jeon SJ, Na DG. Preoperative diagnosis of cervical metastatic lymph nodes in papillary thyroid carcinoma: comparison of ultrasound, computed tomography, and combined ultrasound with computed tomography. Thyroid. 2008;18:411–8.
- Tseng FY, Hsiao YL, Chang TC. Cytologic features of metastatic papillary thyroid carcinoma in cervical lymph nodes. Acta Cytol. 2002;46:1043–8.
- Ustun M, Risberg B, Davidson B, Berner A. Cystic change in metastatic lymph nodes: a common diagnostic pitfall in fine-needle aspiration cytology. Diagn Cytopathol. 2002;27:387–92.
- Choi JS, Chung WY, Kwak JY, Moon HJ, Kim MJ, Kim EK. Staging of papillary thyroid carcinoma with ultrasonography: performance in a large series. Ann Surg Oncol. 2011;18:3572–8.
- Kessler A, Rappaport Y, Blank A, Marmor S, Weiss J, Graif M. Cystic appearance of cervical lymph nodes is characteristic of metastatic papillary thyroid carcinoma. J Clin Ultrasound. 2003;31:21–5.
- 17. Shin LK, Fischbein NJ, Kaplan MJ, Jeffrey RB. Metastatic squamous cell carcinoma presenting as diffuse and punctate cervical lymph node calcifications: sonographic features and utility of sonographically guided fine-needle aspiration biopsy. J Ultrasound Med. 2009;28:1703–7.

Submit your next manuscript to BioMed Central and we will help you at every step:

- We accept pre-submission inquiries
- Our selector tool helps you to find the most relevant journal
- We provide round the clock customer support
- Convenient online submission
- Thorough peer review
- Inclusion in PubMed and all major indexing services
- Maximum visibility for your research

Submit your manuscript at www.biomedcentral.com/submit

