RESEARCH



Open Access

Surgical treatment of intracystic carcinoma of the breast

Masahiro Kitada^{1*}, Satoshi Hayashi¹, Yoshinari Matsuda¹, Kazuhiro Sato¹, Naoyuki Miyokawa² and Tadahiro Sasajima¹

Abstract

Background: Intracystic carcinoma of the breast is a type of breast cancer with favorable prognosis where cancer arises from the cystic wall. However, it is a relatively rare disease, and no general consensus has been reached on its definition, including pathogenesis, extramural invasion, and lymph node metastasis.

Methods: Six patients who underwent surgery at the Department of Surgery at Asahikawa Medical University are presented. In each patient, background factors, diagnosis, surgery, pathological diagnosis, and prognosis were investigated.

Results: Fine needle aspiration showed class V disease in three patients and class III disease in the other three, and lumpectomy was performed for class III patients. Three patients underwent breast-conserving surgery While extramural invasion was seen in three patients, lymph node metastasis was absent in all patients.

Conclusion: When it is difficult to diagnose intracystic carcinoma of the breast by fine needle aspiration, active lumpectomy is necessary. Because extramural invasion and lymph node metastasis have been reported, it is necessary to carefully determine the range of excision and rationally perform lymph node dissection, such as sentinel node biopsy.

Background

Intracystic carcinoma of the breast is a type of breast cancer with favorable prognosis where cancer arises from the cystic wall. It is a relatively rare disease, and includes ductal carcinoma in situ according to the Japanese Society for Breast Cancer.

However intracystic carcinoma is difficult to diagnose than common breast carcinoma, no general consensus has been reached on its definition, including pathogenesis, extramural invasion, and lymph node metastasis. Six patients with this condition were clinically investigated and a literature review was conducted.

Methods

Of 1160 breast cancer patients who underwent surgery at Asahikawa Medical University Hospital from January 2001 to March 2010 subjects were six patients who were histopathologically diagnosed with intracystic

¹Department of Surgery, Asahikawa Medical University, Asahikawa, Hokkaido, Japan

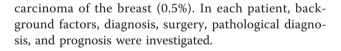

Results

1. Background factors and preoperative diagnosis (Table 1) Patients were one man and five women with an average age of 73.3 years (range: 53 - 89 years); the average age of patients with other forms of breast cancer in comparable stages was lower at 53.6 years (range: 28 - 86 years). The main complaint for all patients was a breast lump, and none reported bloody discharge from the nipple. The length of time from first symptoms to diagnosis was relatively short at 1 - 3 months for the five women, but longer at 1 year for the man. The male patient was not aware of the existence of breast cancer in men, and he visited the hospital only after the tumor had increased in size.

One patient had undergone surgery for breast cancer in the contralateral breast 18 years previously. Mammography (MMG) showed a shape of mass, and ultrasonography (US) confirmed solid component with intracystic



© 2011 Kitada et al; licensee BioMed Central Ltd. This is an Open Access article distributed under the terms of the Creative Commons Attribution License (http://creativecommons.org/licenses/by/2.0), which permits unrestricted use, distribution, and reproduction in any medium, provided the original work is properly cited.

^{*} Correspondence: k1111@asahikawa-med.ac.jp

Full list of author information is available at the end of the article

	Age	Sex	Chief complain	Duration of symptom	Localization	Size of tumor	Liquid status	Cytology
1	65	ď	Breast mass	1 Y	E	2.5 cm	brown	3a
2	53	Q	Breast mass	1 M	А	2.5 cm	bloody	3a
3	81	Q	Breast mass	1 M	С	3.0 cm	bloody	5
4	80	Q	Breast mass	3 M	E	6.0 cm	bloody	3b
5	89	Q	Breast mass	2 M	BE	3.5 cm	bloody	5
6	74	Q	Breast mass	1 M	ED	2.5 cm	bloody	3

Table 1 Background factors and preoperative diagnosis

Localization: A; The inner upper part, B; The inner lower part, C; The outside upper part, D; The outside lower part, E; The under areola part Cytology was diagnosed by the Papanicolous classification.

growth and most cases showed that solid components were variable, regular or irregular in shape. Fine needle aspiration cytology (FNA) revealed light brown cystic fluid in one patient and bloody fluid in the remaining five. It was diagnosed by the Papanicolous classification. Cytologic class was class V in three patients and class III in the other three. Lumpectomy was performed on the three patients with class III cytology.

2. Operation and pathology (Table 2)

Three patients underwent breast-conserving surgery and the other three underwent mastectomy. With regard to lymph nodes, axillary lymph node dissection was performed on two patients and sentinel lymph node biopsy on three patients; lymph node dissection was not performed on one patient. Histopathological analyses showed intracystic papillary carcinoma in all patients, and lymph node metastasis was not seen. Postoperative staging was either 0 or I. A concurrent malignant extramural invasion was seen in four patients (DCIS in one patient, and invasive ductal breast cancer in the other three). One patient had multiple small invasive cancerous lesions around the tumor. One patient tested negative for estrogen receptors and the remaining five tested positive, and hormone therapy was performed for those who tested positive (Tamoxifen (TAM) for the male patient and aromatase inhibitor (AI) for the postmenopausal women). In the three patients who underwent breast-conserving surgery, radiotherapy was performed on the remaining breast. At present, no recurrences have been detected and all patients remain alive without cancer.

Discussion

Intracystic carcinoma of the breast was first reported by Brodie and colleagues [1], and it is a relatively rare disease, accounting for only 0.5 to 1.9% of all breast cancers [2,3]. According to the general rules for clinical and pathological recording of breast cancer, a lesion localized in a cyst is defined as noninvasive intracystic

 Table 2 Operation method, pathological findings, receptor status, treatment and outcome

No	Operative method	P-stage	Grade	Extramural invasion	Vascular invasion	Receptor status	Medical treatment
1	Bt+Ax	0	I	-	ly(-) v(-)	ER(1+) PgR(2+) HER2(3+)	Endocrine therapy (TAM)
2	Bp+Ax	I	I	+(IDC)	ly(-) v(-)	ER(-) PgR(-) HER2(-)	-
3	Вр	0	I	-	ly(-) v(-)	ER(3+) PgR(3+) HER2(2+)	Endocrine therapy (AI)
1	Bt+SN	l	II	+(IDC)	ly(-) v(-)	ER(3+) PgR(-) HER2(-)	Endocrine therapy (AI)
5	Bt+SN	I	I	+(DCIS)	ly(-) v(-)	ER(3+) PgR(3+) HER2(1+)	Endocrine therapy (AI)
6	Bp+SN	I	I	+(IDC)	ly(-) v(+)	ER(3+) PgR(3+) HER2(-)	Endocrine therapy (AI)

Bt: Breast total resection, Bp: Breast partial resection, Ax: Axillal lymph node resection, SN: sentinel node biopsy, IDC: Invasive Ductal Carcinoma, DCIS: Ductal carcinoma in situ, ly: lynph duct invasion, v: vessel invasion, ER: Esterogen reseptor, PgR: Progesteron reseptor, HER2: Human epidermal growth factor receptor type2, TAM: Tamoxifen, AI: Aromatase inhibitor.

carcinoma of the breast, but there is no mention of extramural invasion [4]. However, because it is not easy to prove whether a tumor develops in a benign cyst or a cyst is formed due to the secondary changes associated with tumor necrosis, there is no general consensus on definition of this lesion, including pathogenesis, invasion, and lymph node metastasis. The present report is significant because breast cancer in which a lesion existed within the cystic wall was investigated as intracystic carcinoma of the breast.

Patients with intracystic carcinoma of the breast tend to be older than patients with other forms of breast cancer. In our study, the average age was 73.4 years, which is about 20 years older than the average age of other breast cancer patients (53.6 years). The present study also included one male patient. Since breast cancer in men accounts for only about 1% of all breast cancers, the incidence of intracystic carcinoma of the breast in men appears to be higherand and there is equal to or more than 5% of report [5,6].

Most patients with intracystic carcinoma of the breast have symptoms such as a palpable mass and bloody discharge, and it is relatively easy to delineate a timorous lesion in the cyst by US. Moreover, cyst fluid is characteristically bloody. FNA reveals class IV/V cytology in 63 -65%, but malignant cells are not seen in some cases [7].

We perform FNA on tumorous lesions under US guidance, and if intracystic carcinoma is suspected, cystic fluid is bloody, or FNA reveals a cytologic grade of class III or higher, we actively perform lumpectomy to confirm diagnosis. The level of CEA in the cystic fluid has also been measured, with levels \geq 400 ng/ml reported to indicate malignancy [8]. Because many examples not to be taking MRI imaging in our cases, it wasn't possible to have entered reviewing. There is a report which is useful for the diagnosis of Intracystic carcinoma [9], and it wants to review it in the future.

With regard to therapy, breast-conserving surgery appears to be indicated, but there have been some reports of extramural invasion, intraductal progression, and axillary lymph node metastasis including micrometastases [10,11]. It is therefore necessary to consider the indications for breast-conserving surgery, as in other breast cancers. In the present study, extramural invasion was seen in four of the six patients. Patients with extramural invasion are at increased risk for lymph node metastasis, and axillary lymph node dissection was therefore performed in the past in this situation. However, in recent years, sentinel lymph node biopsy has become a standard procedure, and in intracystic carcinoma of the breast, sentinel lymph node biopsy should be considered for preoperative class V diagnosis. When lumpectomy is performed, sentinel lymph node biopsy is difficult, and in such a case, a reductive operation such as lymph node sampling is needed. With regard to postoperative adjunctive therapy, the same standards as for other types of breast cancer are employed.

Clinicopathological analyses were performed on six patients with intracystic carcinoma of the breast. The results suggested that lumpectomy should be actively performed when cystic fluid is bloody and FNA reveals class III cytology. Since there have been reports of extramural invasion and lymph node metastasis, it will be necessary to carefully determine the extent of resection based on rapid pathological analysis and to perform rational lymph node diagnosis, such as sentinel lymph node biopsy.

Conclusion

When it is difficult to diagnose intracystic carcinoma of the breast by fine needle aspiration, active lumpectomy is necessary. Because extramural invasion and lymph node metastasis have been reported, it is necessary to carefully determine the range of excision and rationally perform lymph node dissection, such as sentinel node biopsy.

Consent statement

Informed consent was obtained from the patients for publication of this research and accompanying images. A copy of the written consent is available for review by the Editor-in-Chief of this journal.

Author details

¹Department of Surgery, Asahikawa Medical University, Asahikawa, Hokkaido, Japan. ²Department of Clinical Pathology, Asahikawa Medical University, Asahikawa, Hokkaido, Japan.

Authors' contributions

MK have operated this case and analyzed all data. SH and YM, KS did the assistant of the operation. NM diagnosed h the pathology of this case. TS is the professor of the surgical science and had a guide. All authors read and approved the final manuscript.

Competing interests

The authors declare that they have no competing interests.

Received: 3 July 2011 Accepted: 4 October 2011 Published: 4 October 2011

References

- Brodie BC: Lectures Illustrative of Various Subjects in Pathology and Surger. London: Longman; 1846, 137-141.
- Faynju OM, Ritter J, Gillanders WE, Eberlein TJ, Dietz JR, Aft R, Margenthaler JA: Therapeutic management of intracystic papillary carcinoma of the breast: the role of radiation and endocrine therapy. *Am J Surg* 2007, 194:497-500.
- 3. Ohlinger R, Frese H, Schwesinger G, Schimming A, Köhler G: Papilary intracystic carcinoma of the female breast-role of ultrasonography-. *Ultraschall Med* 2005, **26**:325-328.
- The Japanese Breast Cancer Society: General Rules for Clinical and Pathological Recording Of Breast Cancer. 2008.
- Kinoshita T, Fukutomi T, Iwamoto E, Takasugi M, Akadhi S, Hasegawa T: Intracystic papillary carcinoma of the breast in a male patient diagnosed by core needle biopsy: a case report. *Breast* 2005, 14:322-324.

- Pacelli A, Bock BJ, Jensen EA, Heerden LA, Reynolds C: Intracystic papillary carcinoma of the breast in a male patient diagnosed by ultrasoundguided core biopsy: a case report. *Breast J* 2002, 8:387-390.
- Van den Wildenberg FJ, Mravunac M, Schaafsma HE, Bruggink ED, Strobbe LJ: Intracystic carcinoma of the breast: diagnosis and treatment in retrospective investigation and published literature. Ned Tijdshr Geneeskd 2003, 147:2612-2615.
- Akamoto J, Maeda K, Iwanaga T, Takemoto T, Takai E, Mituno T: Measurement of CEA in breast cysts containing an intracystic tumor is useful for the diagnosis of intracystic carcinoma (in Japanese). *Rinsho Geka (J Clin Surg)* 2005, 60:371-374.
- Akagi Tomonari, Kinoshita Takayuki, Shien Tadahiro, Hojo Takashi, Sadako Akashi-Tanaka, Yusuke Murata: Clinical and Pathological Features of Intracystic Papillary Carcinomka of the Breast. Surgery Today 2009, 39:5-8.
- Solorzano CC, Middleton LP, Hunt KK, Mirza N, Meric F, Kuerer HM, Ross MI, Ames FC, Feig BW, Pollock RE, Singletary SE, Babiera G: Treatment and outcome of patient with intracystic papillary carcinoma of the breast. *Am J Surg* 2002, 184:364-368.
- 11. Mulligan AM, O'Malley FP: Metastatic potential of encapsulated (intracystic) papillary carcinoma of the breast: a report of 2 cases with axillary lymph node micrometastases. *Int J Surg Pathol* 2007, **15**:143-147.

doi:10.1186/1477-7819-9-116

Cite this article as: Kitada *et al.*: **Surgical treatment of intracystic carcinoma of the breast.** *World Journal of Surgical Oncology* 2011 **9**:116.

Submit your next manuscript to BioMed Central and take full advantage of:

- Convenient online submission
- Thorough peer review
- No space constraints or color figure charges
- Immediate publication on acceptance
- Inclusion in PubMed, CAS, Scopus and Google Scholar
- Research which is freely available for redistribution

BioMed Central

Submit your manuscript at www.biomedcentral.com/submit