World Journal of Surgical Oncology



Case report

Open Access

An unusual case of low-grade tubulopapillary adenocarcinoma of the sinonasal tract

Ashish Bansal*1, Keloth E Pradeep2 and Krishna P Gumparthy1

Address: ¹Department of Histopathology, Wirral Hospitals NHS Trust, Upton, Wirral, CH49 5PE, UK and ²Department of Histopathology, Wrexham Maelor Hospital, Wrexham, UK

Email: Ashish Bansal* - ask4ashish@gmail.com; Keloth E Pradeep - pradeepke@yahoo.com; Krishna P Gumparthy - Krishna.Gumparthy@whnt.nhs.uk

* Corresponding author

Published: 20 May 2008

World Journal of Surgical Oncology 2008, 6:54 doi:10.1186/1477-7819-6-54

This article is available from: http://www.wjso.com/content/6/1/54

This is an Open Access article distributed under the terms of the Creative Commons Attribution License (http://creativecommons.org/licenses/by/2.0), which permits unrestricted use, distribution, and reproduction in any medium, provided the original work is properly cited.

Received: 3 November 2007 Accepted: 20 May 2008

© 2008 Bansal et al; licensee BioMed Central Ltd.

Abstract

Background: Low-grade papillary adenocarcinomas of the sinonasal tract are rare neoplasms. Over recent years, little doubt remains that this tumour represents a separate entity based on morphology, ultrastructural features and behaviour. We outline a case of this rare entity displaying a not hitherto described immunophenotype.

Case presentation: A 32 year old man presented recurrent epistaxis was evaluated with endoscopy which revealed a well circumscribed pedunculated mass lesion in left nares. The mass was arising from the nasal septum which was excised along with the mass. The biopsy revealed lowgrade, non-intestinal type sinonasal tubulopapillary adenocarcinoma.

Conclusion: TTF-I immunoreactivity in absence of thyroid or pulmonary primary in the present case remains an enigma. However, this raises the possibility of the utility of this antibody to predict a better clinical outcome in the subset of low grade non-intestinal sinonasal adenocarcinoma. More cases of similar morphological appearance may need to be examined for TTF-I immunoreactivity and clinically followed up to establish this theory.

Background

Sinonasal adenocarcinomas are rare tumours accounting for 0.4% [1] of all human neoplasms, of which adenocarcinoma accounts for 13% [2]. We outline a case of this rare entity displaying an unusual immunophenotype.

Case presentation

A 32 year old man who had recurrent episodes of epistaxis was seen in the ENT outpatient clinic. Flexible endoscopy revealed deviation of the nasal septum to the left. Arising from the posterior end of the left nasal septum was a pedunculated well-circumscribed lesion. Magnetic resonance imaging revealed no other abnormalities. At opera-

tion, a lobulated solid mass was seen. The mucosa anterior to the mass had become detached. The underlying bone was removed but did not look involved. Postoperative recovery was uneventful and he was discharged the next day. The lesion was suspected to be a haemangioma. Previous episodes of epistaxis were treated with silver nitrate cautery. The patient has no significant past medical history. He is a non-smoker, was not on any regular medication and had no relevant occupational history. Subsequently, the patient had two further operations. Firstly, removal of the posterior aspect of the nasal septum was performed four months after removal of this mass. Secondly, a biopsy of the nostril was undertaken. The former revealed mucosal fragments incorporating seromucinous glands with intervening chronic inflammation of the stroma but no evidence of residual adenocarcinoma. The latter showed inflammatory granulation tissue around suture granulomata from previous surgery. Since initial presentation over two years ago, the patient remains free of recurrence or metastatic disease and does not have any lesions in his lungs or thyroid gland.

Macroscopically, two yellow-white polypoid fragments of tissue, measuring 10 and 4 mm in maximum dimension were received. Histologically, these fragments were partly covered by focally ulcerated squamous epithelium. The underlying stroma was infiltrated by a neoplasm with a complex papillary and tubular configuration, lined by moderately dysplastic pale columnar epithelium with intervening spindle shaped cells (Figure 1 and 2).

Immunohistochemical labelling revealed diffuse positivity with antibodies to EMA, CAM 5.2, CK 7, CK 19 and TTF-1 (Figure 3). The cells were negative with CK 20, CEA, S-100 protein, thyroglobulin, SMA and p63. The appearances were consistent with a low-grade, non-intestinal type sinonasal tubulopapillary adenocarcinoma.

Discussion

As described recently [3], low-grade tubulopapillary adenocarcinoma represents a distinctive sinonasal adenocarcinoma. Historically, one of the earliest classifications was

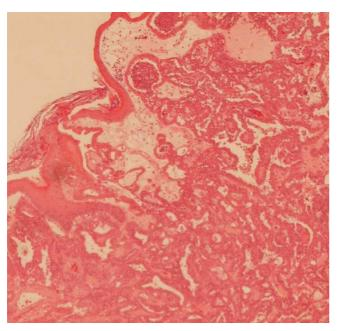

Figure 1 Low Power photomicrograph (×40) of this entity: low-grade non-intestinal tubulopapillary adenocarcinoma of the sinonasal tract with overlying surface squamous epithelium.

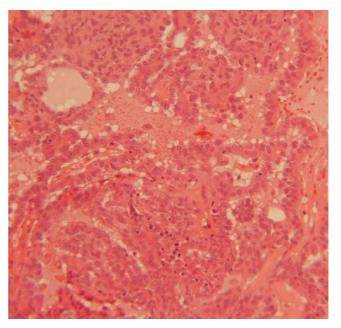

Figure 2
High power photomicrograph (×250): complex tubules and papillae lined by mild/moderately dysplastic pale columnar cells.

based on whether the tumour arose from the surface mucosal epithelium or from submucosal seromucinous glands [4]. However, this separation was flawed in that the latter are direct invaginations of the former. Subsequently, some pathologists began to classify these tumours solely as high-grade or low-grade adenocarcinomas based on their histological appearance [5]. In view of the histological resemblance of sinonasal adenocarcino-

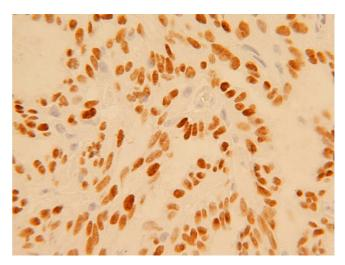

Figure 3 Immunohistochemical nuclear positivity for thyroid transcription factor 1 (TTF-1).

mas to intestinal and submucosal seromucinous glands, classifications [6] have tended to categorise such tumours into intestinal and non-intestinal types. The current WHO classification [7] of these tumours considers two categories: intestinal and non-intestinal types of high and low grade sub-types. In addition, sinonasal tumours of the salivary gland type are identified too. The high grade types in both groups of adenocarcinomas and the overall category of intestinal type are described to have a worse prognosis.

The importance of recognition and separation of this neoplasm from other types of sinonasal adenocarcinoma is critical as it virtually never metastasizes and has an excellent prognosis. Unlike this case, Franchi et al. [8], have recently described two cases positive for basal cell markers, demonstrating that at least a subset of these tumours are most likely salivary-type in origin. With the possible exception of a low proliferation index, immunohistochemical markers have so far proved unhelpful. Immunohistochemistry for intestinal type adenocarcinoma is known to reveal positivity for pancytokeratin, EMA, B72.3, BerEP4, Leu M1, CK20, CDX2 and variable CK7 immunoreactivity. In this case, the tumour showed diffuse positivity with antibodies to EMA, CAM 5.2, CK7, CK19 and TTF-1 and no expression (negative) with CK 20, CEA, S-100 protein, thyroglobulin, SMA and p63.

Conclusion

There is no published data on the role of TTF-1 in adult primary nasal adenocarcinomas. To date, we are unaware of any occult thyroid or pulmonary tumours in our patient to explain the TTF-1 immunoreactivity. The significance of this unexpected immunohistochemical labelling remains an enigma. However, this unusual TTF-1 positivity raises the possibility of the utility of this antibody to predict a better clinical outcome in the subset of low grade non-intestinal sinonasal adenocarcinoma. More cases of similar morphological appearance may need to be examined for TTF-1 immunoreactivity and clinically followed up to establish this theory.

Competing interests

The authors declare that they have no competing interests.

Authors' contributions

AB conducted a literature search, took the photomicrographs and drafted the manuscript; KEP edited the manuscript; KPG is the consultant who reported the biopsies and proofread the final manuscript. All authors read and approved the final manuscript.

Acknowledgements

Written informed consent was obtained from the patient to publish this case report.

We wish to thank Dr T R Helliwell (Head & Neck specialist) for reviewing this case and corroborating the diagnosis.

References

- Abecasis J, Viana G, Pissarra C, Pereira T, Fonseca I, Soares J: Adenocarcinomas of the nasal cavity and paranasal sinuses: a clinicopathological and immunohistochemical study of 14 cases. Histopathology 2004, 45:254-259.
- Harbo G, Grau C, Bundgaard T, Overgaard M, Elbrønd O, Søgaard H, Overgaard J: Cancer of the nasal cavity and paranasal sinuses. Acta Oncol 1997, 36:45-50.
- Skalova A, Cardesa A, Leivo I, Pfaltz M, Ryska A, Simpson R, Michal M: Sinonasal tubulopapillary low-grade adenocarcinoma. Histopathological, immunohistochemical and ultrastructural features of poorly recognised entity. Virchows Arch 2003, 443:152-158.
- Kleinsasser O: Terminal tubulus adenocarcinoma of the nasal seromucous glands. A specific entity. Arch Otorhinolaryngol 1985, 241:183-193.
- Heffner DK, Hyams VJ, Hauck KW, Lingeman C: Low-grade adenocarcinoma of the nasal cavity and paranasal sinuses. Cancer 1982, 50:312-322.
- Franquemont DW, Fechner RE, Mills SE: Histologic classification of sinonasal intestinal-type adenocarcinoma. Am J Surg Pathol 1991, 15:368-375.
- Barnes L, Eveson JW, Reichart P, Sidransky D, (Eds): World Health Organization Classification of Tumours. Pathology and Genetics of Head and Neck Tumours Lyon: IARC Press; 2005:22-23.
- Franchi A, Palomba A, Massi D, Biancalani M, Sardi I, Gallo O, Santucci M: Low-grade salivary type tubulopapillary adenocarcinoma of the sinonasal tract. Histopathology 2006, 48:881-884.

Publish with **Bio Med Central** and every scientist can read your work free of charge

"BioMed Central will be the most significant development for disseminating the results of biomedical research in our lifetime."

Sir Paul Nurse, Cancer Research UK

Your research papers will be:

- available free of charge to the entire biomedical community
- peer reviewed and published immediately upon acceptance
- cited in PubMed and archived on PubMed Central
- yours you keep the copyright

Submit your manuscript here: http://www.biomedcentral.com/info/publishing_adv.asp

